Journal of Applied Pharmaceutical Science Vol. 3 (02), pp. 132-138, February, 2013 Available online at http://www.japsonline.com DOI: 10.7324/JAPS.2013.30223

ISSN 2231-3354 (CC) BY-NC-SA

# Silibinin attenuates arsenic induced alterations in serum and hepatic lipid profiles in rats

# Muthumani M and Milton Prabu S\*

Department of Zoology, Faculty of Science, Annamalai University, Annamalainagar - 608002, Tamilnadu, India.

# ARTICLE INFO

Article history: Received on: 08/01/2013 Revised on: 29/01/2013 Accepted on: 17/02/2013 Available online: 28/02/2013

Key words:

Arsenic, Silibinin, Liver, Lipids, Rats

# ABSTRACT

To study the protective effect of silibinin against arsenic induced alterations in the serum and hepatic lipid profiles in rats. In this context, the chronic oral exposure of sodium arsenite as the source of arsenic (As) at 5mg/kg/bw with silibinin (SB) 75mg/kg/bw for 28 days. In the present experiment, the elevated levels of serum hepatic markers such as aspartate transaminase (AST), alanine transaminase (ALT),alkaline phosphatise(ALP) and serum cholesterol, triglycerides, low density lipoprotein (LDL), very Low Density Lipoprotein (VLDL), tissue triglycerides and cholesterol with concomitant decrease in serum HDL and tissue phospholipids were observed in As intoxicated rats. Pre-administration of SB with As was found to protect against adverse changes in the serum and hepatic tissue lipid profile in rats. Our results suggest that SB exerts a hypolipidemic effect against arsenic induced toxicity in liver by restoring the altered levels of lipids. The protective effects of SB on serum and liver as evidenced by the clear restoration of lipid profile in rats.

# INTRODUCTION

Arsenic, the naturally occurring metalloid, exerts its carcinogenic and genotoxic effect on living organism in different parts of the world (Hartwig et al., 1997). And also the derivative of arsenic as herbicides; insecticides, rodenticides, food preservatives, and fossil fuel are drastically contaminating drinking water (Bode and Dong, 2002; Yih et al., 2002). Moreover, As induced toxicity has been reported to be associated with a variety of dermatitis, cardiovascular cancers, diseases, peripheral neuropathy, diabetes mellitus, (Wang et al., 2002; Chen et al., 2007; Mumford et al., 2007; Tapio and Grosche, 2006; Meliker et al., 2007; Mazumder et al., 1998) renal failure and liver dysfunction(Miltonprabu and Muthumani, 2012; Muthumani and Miltonprabu,2012a). Therefore, liver disease could be a major risk of environmental arsenic exposure in World wide. The liver is the primary target organ for the metabolism of arsenicals.

Dr. S. Milton Prabu; Assistant Professor Department of Zoology Annamalai University Annamalainagar 608 002. Tamil Nadu, India. Tel: +91 09842325222; Fax: +91 4144 238080

The major metabolic pathway of inorganic arsenic in humans is its methylation in the liver. Arsenite salt may exert its,toxicity through reactions with thiols in cells (Hossain et al., 2000; Akhand et al., 2002) especially vicinal dithiols (Flora et al., 2008). On the other hand, recent results suggest that arsenic may also exert its toxicity through the generation of reactive oxygen species (ROS). Arsenic compounds during their metabolism in cells may generate reactive oxygen species (Muthumani and Miltonprabu, 2012b). In addition, oxidative DNA damage, acquired tolerance to apoptosis, enhanced cell proliferation, altered DNA methylation, genomic instability, and aberrant estrogens signalling have been reported to be involved in the liver toxicity caused by arsenic (Rossman,2003).Hepatic cancer and other hepatic disorders are considered to be the major causes of arsenicrelated mortality (Liu et al., 1992; Liu et al., 2002; Zhou et al., 2002). Earlier literatures showed that the plant constituents with antihepatotoxic potential, a number of medicinal preparations proved to exhibit a protective effect against As induced organ toxicity (Muthumani and Miltonprabu, 2012b).

<sup>\*</sup> Corresponding Author

Silibinin (SB), a polyphenolic flavonoid antioxidant of silymarin, isolated from the seeds or fruits of milk thistle (*Silibum marianum* (L.) Gaertn.), has been used as a traditional medicine, against various hepatic ailments (Saller *et al.*, 2001) and cancer (Singh and Agawal,2002).SB is reported to have a broad spectrum of biological activities such as hepatoprotective (Ferenci,1989), antioxidant (Saller *et al.*, 2001), metal chelation (Pietrangelo *et al.*, 1995) free radical-scavenging (Winterbourn,2008). The present study was carried out to investigate the effect of SB on hepatic toxicity assessed by serum and hepatic tissue lipid profiles in rats intoxicated by As.

# MATERIALS AND METHODS

#### Chemicals

Arsenic, silibinin, 1,1',3,3'-tetramethoxy propane, bovine serum albumin, Hank's balanced salt solution, Ficol histopaque-1077, phosphate buffered saline and SYBR green-I were purchased from Sigma Chemical Co., St. Louis, MO, USA. All other chemicals and solvents were of certified analytical grade and purchased from S.D. Fine Chemicals, Mumbai or Himedia Laboratories Pvt. Ltd., Mumbai, India. Reagent kits were obtained from span Diagnostics, Mumbai, India. Chemical structure of silibinin is shown in Fig. 1.

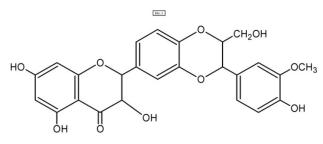

Fig. 1: Chemical structure of silibinin  $(C_{25}H_{21}O_{10})$ .

# Animals and diet

Healthy adult male albino rats of Wistar strain, bred and reared in Central Animal House, Department of Experimental Medicine, Rajah Muthiah Medical College, Annamalai University were used for the experiment. Males were preferred in order to avoid complications of the oestrous cycle. Animals of equal weight (170-190 g) were selected and housed in polypropylene cages lined with husk and kept in a semi-natural light/dark condition (12 h light/12 h dark). The animals had free access to water and were supplied with standard pellet diet (Amrut Laboratory Animal Feed, Pranav Agro Industries Ltd., Bangalore, India), constitution of protein (22.21%), fat (3.32%), fibre (3.11%), balanced with carbohydrates (> 67\%), vitamins and minerals. Animal handling and experimental procedures were approved by the Institutional Animal Ethics Committee, Annamalai University (Registration Number: 684/2010/CPCSEA) and the animals were cared in accordance with the "Guide for the care and use of laboratory animals" and "Committee for the purpose of control and supervision on experimental animals".

#### **Experimental design**

In the present study, As was administered intragastrically at a dose of 5 mg/kg body weight/ day for 4 weeks, which was 1/8 of the oral  $LD_{50}$  values in rats (North *et al.*, 1997). Control group received the vehicles only, experimental rats were subdivided into two groups (2 and 3). Drug control group received the SB (dissolved in 0.5% of carboxy methyl cellulose, CMC) alone.

**Group 1 :** Rats were administered with normal saline and CMC solution for 4 weeks and treated as control.

**Group 2 :** Rats were administered with As (5 mg/kg BW day) for 4 weeks and treated as toxic control.

**Group 3 :** Rats were pre-administered with SB, (75 mg/kg BW day) followed by As (5 mg/kg BW day) for 4 weeks.

**Group 4 :** Rats were administered with SB alone (75 mg/kg BW day) for 4 weeks.

Food and water intake was recorded and rats were weighed every week. Fourty-eight hours after the administration of the last dose, the animals were anaesthetised with an intramuscular injection of ketamine hydrochloride (24 mg/kg) and sacrificed by decapitation. Blood was collected and serum was separated and used for lipid analysis. The liver tissue was dissected out, washed in ice-cold saline, and patted dry and weighed. The liver tissue was used for the lipid extraction.

#### Activities of serum marker enzymes

The activities of serum aspartate aminotransferase (E.C. 2.6.1.1), alanine aminotransferase (E.C. 2.6.1.2) and alkaline phosphatase (E.C.3.1.3.1) were assayed using commercially available diagnostic kits (Sigma diagnostics (I) Pvt. Ltd., Baroda, India).

#### Lipid extraction from liver tissue

To 500mg of the liver tissue 150mL of chloroform methanol mixture in the ratio (2: 1) was added and the homogenate was prepared. This step was repeated three times to completely homogenize the residue and extract the lipid. The three extracts were pooled and the volume was measured. The contents were transferred to a separating funnel .The chloroform layer was then transferred to a flat bottom flask through anhydrous  $Na_2SO_4$ . The contents were flash evaporated to concentrate the extract. This concentrated mixture was then made to a known volume with chloroform. A volume of 1mL of the extract was transferred to a preweighed vial and aliquots were taken for the following estimations.

#### Lipid estimation

Cholesterol was estimated by the method of Parekh and Jung (1970). Phospholipids were estimated according to the method of Rouser et al (1970). Triglycerides were estimated according to the method of Rice (1970).

# Serum lipoproteins

Serum Lipoproteins were fractionated by a dual precipitation technique as described by Wilson et al (1988).

#### Histopathological studies

For qualitative analysis of liver histology, the tissue samples were fixed for 48 h in 10% formalin-saline and dehydrated by passing successfully in different mixture of ethyl alcohol, water, cleaned in xylene and embedded in paraffin. Sections of the tissues (5-6 $\mu$ m thick) were prepared by using a rotary microtone and stained with haematoxylin and eosin dye, which was mounted in a neutral deparaffined xylene medium for microscopical observations. Six rats from each group were sacrificed for analyzing the hepatic histological examinations.

#### Statistical analyses

Data were analyzed by one way analysis of variance (ANOVA) followed by Duncan's multiple range test (DMRT) using a commercially available statistics software package (SPSS<sup>®</sup> for Windows, V. 13.0, Chicago, USA). Results were presented as mean±SD.P values <0.05 were regarded as statistically significant.

# RESULTS

#### General effect of SB in As-treated rats

Table: 1 represents the effect of As and SB on food and water intake, body weight gain and liver-body weight ratio (%) in control and experimental animals. In As treated rats, water and pellet diet consumption significantly (P<0.05) reduced with decrease in body weight gain. A significant (P<0.05) increase in liver-body weight ratio was noticed in As+SB treated. No significant changes were observed between control and SB administered rats.

# Serum hepatic Markers

The serum hepatic marker activities of ALT, AST, and ALP were significantly (P<0.05) increased in the arsenic-treated rats when compared to the normal control group (Fig. 2). Pretreatment with SB leads to the protective role in the restoration of these hepatic markers was observed in the As treated with SB group.

# Serum total cholesterol triglycerides, HDL, LDL and VLDL levels

Serum total cholesterol,triglyceride LDL and VLDL levels were significantly increased (P<0.05) and that of HDL level was decreased significantly (P<0.05) in As administered rats compared to that of control animals. In rats pretreted with SB along with As the HDL level was significantly increased (P<0.05), whereas serum cholesterol, triglyceride, LDL and VLDL levels were significantly reduced (P<0.001) compared to rats treated with As alone. These levels were no significant in rats treated with SB alone when compared to the control (Fig 3).

#### Tissue total cholesterol, phospholipid and triglyceride levels

The tissue phospholipid decreased significantly (P<0.05) whereas tissue total cholesterol and triglyceride levels were found to be significantly increased (P<0.05) in rats administered As alone.

Rats pretreated with SB along with As registered a significant increase (P<0.05) in tissue phospholipid content whereas tissue cholesterol and triglyceride levels were decreased significantly (P<0.05) compared to rats treated with As alone. These levels in SB alone treated rats were no significant when compared to control animals (Fig 4).

#### **Histopathological Studies**

Histopathological investigations showed that the administrations of As in rats produced severe hepatic damage including extensive degeneration of hepatocytes with necrosis, inflammation, vacuolization, inflammatory cell infiltration and fatty degenerative changes (Figs. 5B) when compared with control rats (Fig. 5A).

The histopathological abnormalities induced by As were significantly attenuated in the liver of rats administered with SB (Fig. 5C). The histoarchitectural pattern of liver was almost normal in SB administered rats (Fig. 5D).

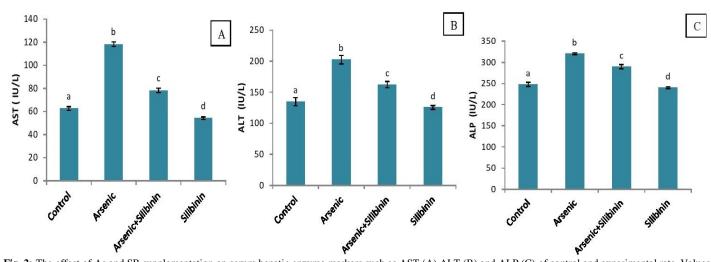

Fig. 2: The effect of As and SB supplementation on serum hepatic enzyme markers such as AST (A), ALT (B) and ALP (C) of control and experimental rats. Values are mean±SD for 6 rats in each group; <sup>a, b,c and d</sup> Values are not sharing a common superscript letter (a, b and c) differ significantly at P<0.05 (DMRT).

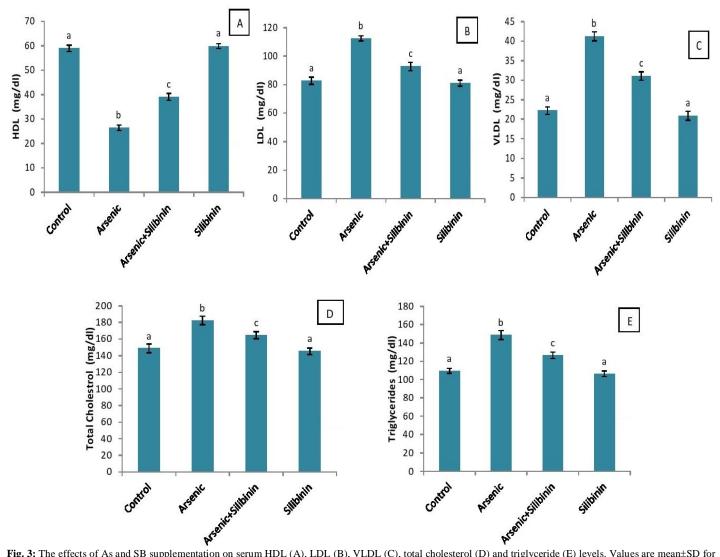

**Fig. 3:** The effects of As and SB supplementation on serum HDL (A), LDL (B), VLDL (C), total cholesterol (D) and triglyceride (E) levels. Values are mean±SD for 6 rats in each group; <sup>a, b and c</sup> Values are not sharing a common superscript letter (a, b and c) differ significantly at P<0.05 (DMRT).

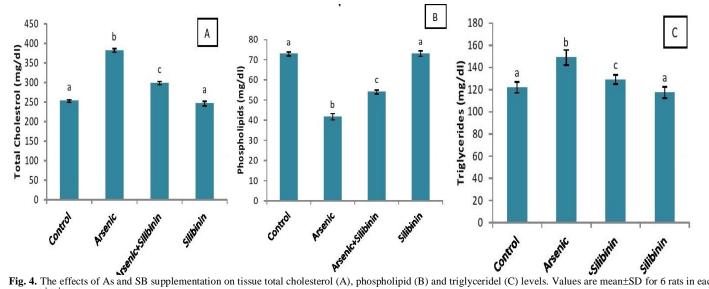

Fig. 4. The effects of As and SB supplementation on tissue total cholesterol (A), phospholipid (B) and triglyceridel (C) levels. Values are mean±SD for 6 rats in each group; <sup>a, b and c</sup>Values are not sharing a common superscript letter (a, b and c) differ significantly at P<0.05 (DMRT).

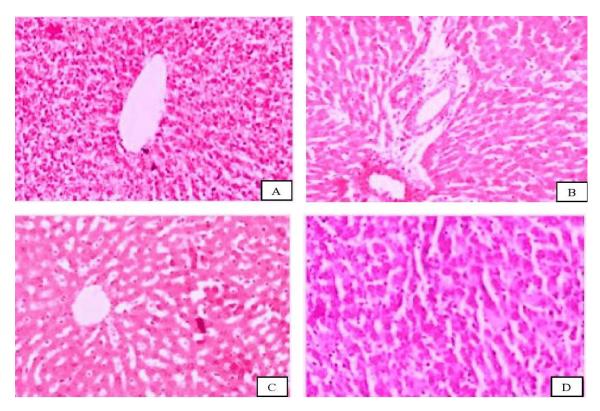

Fig. 5: Representative photographs from the liver of control and experimental rats: A) section of control liver showing the central vein and normal arrangement of hepatocytes around the central vein (H and E, 40X), B) section of liver treated with arsenic showing the extensive inflammation, degeneration of hepatocytes with necrosis, vacuolization, inflammatory cell infiltration and fatty degenerative changes (H and E, 40X), C) section of liver treated with arsenic and silibinin showing significant improvement of hepatic histoarchitecture (H and E, 40X) and D) section of liver treated with silibinin showing the normal histoarchitectural pattern of hepatic parenchyma (H and E, 40X).

Table. 1: Changes in body weight, body weight gain, food intake, water in	intake and organ-body weight ratio in control	ol and experimental rats.
---	---	---------------------------

Var	iables	Control	Arsenic	Arsenic + Silibinin	Silibinin
Body weight	Initial (g)	182±7.57	175±8.14	178±8.54	181±6.94
Body weight	Final (g)	210±9.98	198±9.22	204±9.17	211±10.12
Body weight gain (%)		18.55	10.87	14.59	18.63
Food intake (g/100 g bw/day)	)	$10.78 \pm 0.72^{a}$	$7.62 \pm 0.47^{b}$	9.53±0.95°	$10.32\pm0.54^{a}$
Water intake (mL/rat/day)		$20.82 \pm 1.98^{a}$	14.65±1.12 <sup>b</sup>	17.30±1.60°	$20.44 \pm 2.02^{a}$
Organ-body weight ratio (%) liver		$1.98{\pm}0.57^{a}$	2.87±0.51 <sup>b</sup>	2.01±0.12 <sup>c</sup>	1.72±0.24 <sup>a</sup>

# DISCUSSION

In this present study, arsenic treatment induced hepatic injury via alterations of lipid profiles, after 28 days with noticeable alterations in its liver function. Lipids are precursors for hormones, and are used for energy storage, and they have a prominent role as messengers and regulators of inflammation (Watson, 2006). Moreover, lipids are one of the most susceptible targets of free radicals (Rajani and Purnima, 2009). This oxidative stress induced lipid peroxidation causes many pathological events. Increased level of TG also lead to many diseases like Diabetes mellitus, obesity, chronic renal disease, primary hyperlipoproteinemia carry high risk of cardiovascular disorder (CVD) (Ford, 2002). Hypertriglyceridemia in combination with abnormally low concentrations of HDL cholesterol (high density lipoprotein cholesterol) is one the most common atherogenic profile of lipid metabolism of high prevalence seen in Indian population (Enas and Mehta, 1995; Vijaya Padma et al., 2012). Hyperlipidemia and

hypercholesterolemia are reported as the major risk factors in life style related diseases such atherosclerosis and related cardiovascular complications including cerebral paralysis and myocardial infarction (Chovaneikova and Simek, 2001). Prevention or treatment of such disorders can be achieved through diet and/or drug administration (Grundy *et al.*, 2004; LaRosa *et al.*, 1990). So the present investigation designed to prevent the As induced alterations in serum and hepatic lipid profiles.

Liver is the major target organ for As induced hepatotoxicity (Muthumani and Miltonprabu, 2012a), because metabolism of As involved only in liver. Increased levels hepatic marker enzymes (AST, ALT and ALP) indicate the permeability and damage and/or necrosis of hepatocytes (Goldberg and Watts, 1965). These membrane bound enzymes are unequally released into bloodstream depending on the pathological phenomenon (Sillanaukee, 1996). In the present study, we have found that As intoxication caused a significant increase in the activities of AST, ALT and ALP which could be due to severe damage of membrane of hepatocytes and also these result correlated with our previous finding (Muthumani and Miltonprabu, 2012a). supplementation of SB along with As significantly normalized the levels of hepatic marker enzymes, which indicates the protective influence of SB on As induced alterations in membrane and that may reduce the hepatic dysfunction due to its membrane stabilization properties against ROS mediated oxidative hepatocellular injury (Basiglio et al., 2009). Serum total cholesterol, LDL, VLDL and triglycerides significantly increases in the As treated rats followed by a significant decrease in the HDL cholesterol. A significant increase in the cholesterol and triglyceride values followed by a significant decrease in the phospholipid level was observed in the liver tissue of As treated rats which is an indication of severe As induced hyperlipidemia. As induced alterations in hepatic lipid profiles were reported earlier by Chattopadhyay et al (2011). The results of the present investigation are in line with the above mentioned report. Moreover rats administered with SB along with As showed significantly reduced levels of the serum total cholesterol, LDL, VLDL, triglycerides and tissue total cholesterol and triglyceride whereas the serum HDL cholesterol and tissue phospholipid levels were significantly increased when compared with As treated rats. Mostly flavonoid compounds are free radicals scavengers and exhibits lipid peroxidation lowering effect by radical scavenging activity. SB is a phenolic flavonoid found in silymarin, isolated from the seeds or fruits of milk thistle of Silibum marianum. The structure of SB plays an important role in its antioxidant effect. SB encounters the As induced free radicals via carbonyl oxygen and OH groups (3-OH or 5-OH) to form the metal-oxygen bonds in the complexes (Naso et al., 2011) and also confer higher stability to the radical form and to participate in electron donating to the free radicals. It was suggested that the antioxidant activity of SB exhibited by their structural features lead to neutralizing of As induced ROS. Lipophilic nature of SB also lead to distributed on the surface of the lipid bilayers as well as in the aqueous phase could scavenge free radicals. SB also showed antioxidant and free radical scavenging actions (Basiglio et al., 2009). SB being a potent antioxidant exhibits scavenging effect on As induced free radicals and maintain serum and tissue lipid profile at near normal values.

Histopathological examination of liver revealed that As intoxication caused severe pathological alterations in the tissue. However, pre-treatment with SB could prevent the changes and also maintain the ultra structure almost similar to that of the normal control. More specifically SB exerted its protective action against As induced oxidative hepatic damage, probably through its capacity to quickly and efficiently scavenge lipid peroxyl radicals before they attack membrane lipids and thereby maintain the normal hepatic architecture (Erlejman *et al.*, 2004).

# CONCLUSION

From the above investigation it is obvious that As induced alteration in the lipid profile can be attenuated by SB. Our

study recommended the use of natural free radical scavenger SB in diet to reduce toxic effects of As.

#### ACKNOWLEDGEMENTS

Authors extended their thanks to Professor and Head department of Zoology, Annamalai University and UGC- SAP for their support.

#### **ABBREVIATIONS**

As – Arsenic

SB - Silibinin

AST - Aspartate transaminase

ALT - Alanine transaminase

ALP – Alkaline phosphatise

LDL - Low density lipoprotein

VLDL – Very low density lipoprotein

HDL – High density lipoprotein

#### REFERENCES

Akhand A.A., Du J., Liu W., Hossain K., Miyata T., Nagase F., Kato M., Suzuki H. and Nakashima I. Redox-Linked Cell Surface-Oriented Signaling for T-Cell Death. Antioxid. Redox Signal. 2002: 4: 445-454.

Basiglio C.L., Sanchez Pozzi E.J., Mottino A.D. and Roma M.G. Differential effects of silymarin and its active component SB on plasma membrane stability and hepatocellular lysis. Chemico. Biol. Interact. 2009: 179: 297–303.

Bode A.M. and Dong Z. The paradox of arsenic: molecular mechanisms of cell transformation and chemotherapeutic effects. Crit. Rev. Oncol. Hematol. 2002:42: 5–24.

Chattopadhyay S., Maiti S., Maji G., Deb B., Pan B. and Ghosh D. Protective Role of Moringa oleifera (Sajina) Seed on Arsenic-Induced Hepatocellular Degeneration in Female Albino Rats. Biol. Trace Elem. Res. 2011: 142: 200–212.

Chen C.J., Wang S.L., Chiou J.M., Tseng C.H., Chiou H.Y., Hsueh Y.M., Chen S.Y., Wu M.M and Lai M.S. Arsenic and diabetes and hypertension in human populations: a review. Toxicol Appl. Pharmacol. 2007:222: 298-304.

Chovaneikova M. and Simek V. Effects of high-fat and Chlorella vulgaris feeding on changes in lipid metabolism in mice. Biologia Bratislava 2001:56: 661-666.

Enas E.A. and Mehta J. Malignant coronary artery disease in young asian indians: Thoughts on pathogenesis, prevention, and therapy. Clin. Cardiol. 1995:18: 131-135.

Erlejman A.G., Verstraeten S.V., Fraga C.G. and Oteiza P.I. The interaction of flavonoids with membranes: potential determinant of flavonoid antioxidant effects. Free Radical Res. 2004:38: 1311–1320.

Ferenci P. Randomized controlled trial of silymarin treatment in patients with cirrhosis of the liver. J. Hepatol., 1989: 9: 105–113.

Flora S.J.S., Mittal M. and Mehta A. Heavy metal induced oxidative stress and its possible reversal by chelation therapy. Indian J. Med. Res. 2008:128: 501–523.

Ford E.S., Giles W.H. and Dietz W.H. Prevalence of the metabolic syndrome among US adults. JAMA. 2002:287: 356-359.

Goldberg D.M. and Watts C. Serum enzyme changes as evidence of liver reaction of oral alcohol. Gastroenterology. 1965:49: 256–261.

Grundy S.M., Cleeman J.I., Merz C.N.B., Brewer H.B. Jr., Clark L.T. and Hunninghake D.B. Implications of recent clinical trials for the National Cholesterol Education Program Adult Treatment Panel III guidelines. Circulation. 2004:110: 227-239. Hartwig A., Groblinghoff U.D., Beyersmann D., Natarajan A.T., Filon R. and Mullenders L.H. Interaction of arsenic (III) with nucleotide excision repair in UV-irradiated human fibroblasts. Carcinogenesis. 1997:18: 399–405.

Hossain K., Akhand A.A., Kato M., Du J., Takeda K., Wu J., Takeuchi K., Liu W., Suzuki H. and Nakashima I. Arsenite induces apoptosis of Murine T ymphocytes through membrane raft-linked signaling for activation of cJun amino-terminal kinase. J. Immunol. 2000:165: 4290-4297.

LaRosa J., Hunninghake D., Bush D., Criqui M.H., Getz G.S. and Gotto A.M.Jr. The cholesterol facts. A summary of the evidence relating dietary fats, serum cholesterol, and coronary heart disease. A joint statement by the American Heart Association and the National Heart, Lung, and Blood Institute. The Task Force on Cholesterol Issues, American Heart Association. Circulation. 1990:81: 1721-1733.

Liu D.N., Lu X.Z., Li B.L., Zhou D.X., Li F.X., Zheng D.H. and Wang K.H. Clinical analysis of 535 cases of chronic arsenic poisoning from coal burning. Chin. J. Med. 1992:31:560-562.

Liu J., Zheng B., Aposhian H.V., Zhou Y., Cheng M.L., Zhang A.H. and Waalkes M.P. Chronic arsenic poisoning from burning higharsenic-containing coal in Guizhou, China. Environ. Health Perspect. 2002:110: 119-122.

Mazumder D.N.G., Haque R., Gosh N., De B.K., Santra A., Chakraborty D. and Smith A.H. Arsenic levels in drinking water and the prevalence of skin lesions in West Bengal, India. Int. J. Epidemio. 1998:27: 871-877.

Meliker J.R., Wahl R.L., Cameron L.L. and Nriagu J.O. Arsenic in drinking water and cerebrovascular disease, diabetes mellitus, and kidney disease in Michigan: a standardized mortality ratio analysis. Environ. Health. 2007: 2: 4-6.

Miltonprabu S. and Muthumani M. Silibinin ameliorates arsenic induced nephrotoxicity by abrogation of oxidative stress, inflammation and apoptosis in rats. Mol Biol Rep. 2012 DOI 10.1007/s11033-012-2029-6.

Mumford J.L., Wu K., Xia Y., Kwok R., Yang Z., Foste J. and Sanders W.E. Jr. Chronic Arsenic Exposure and Cardiac Repolarization Abnormalities with QTInterval Prolongation in a Population-based Study. Environ. Health Perspect. 2007:115: 690-694.

Muthumani M. and Miltonprabu S. Silibinin potentially protects arsenic induced oxidative hepatic dysfunction in rats. Toxicol. Mech. Methods, 2012a:22: 277–288.

Muthumani M. and Miltonprabu S. Arsenic Induced Oxidative Stress and Its Possible Reversal by Chelation Therapy. A Journal of Toxicology. 2012b:2: 16-37.

Naso L.G., Ferrer E.G., Butenko N., Cavaco I., Lezama L., Rojo T., Etcheverry S.B. and Williams P.A.M. Antioxidant, DNA cleavage, and cellular effects of silibinin and a new oxovanadium(IV)/silibinin complex. J. Biol. Inorg. Chem. 2011:16:653–668.

North D.W., Gibb H.J. and Abernathy C.O. As: past, present and future considerations. In: Abernathy, C.O., Calderon, R.L., Chappell, W.R. (Eds.), As Exposure and Health Effects, London, Chapman and Hall 1997:407–423.

Parekh A.C. and Jung D.H. Cholesterol determination with ferric acetate-uranium acetate and sulfuric acid-ferrous sulphate reagents. Anal. Chem. 1970:42: 1423-1427.

Pietrangelo A., Borella F., Casalgrandi G., Montosi G., Ceccarelli D., Gallesi D., Giovannini F., Gasparetto A. and Masini A. Antioxidant activity of silybin in vivo during long-term iron overload in rats. Gastroenterology. 1995:109:1941–1949.

Rajani G. and Purnima A. In vitro antioxidant and antihyperlipidemic activities of Bauhinia variegata Linn. Indian J. Pharmacol. 2009:41: 227-232.

Rice E.W. Standard method of clinical chemistry. New York:Academic Press.1970.

Rossman T.G. Mechanism of arsenic carcinogenesis: An integrated approach. Mutat. Res. 2003:533: 37-66.

Rouser G., Fleischer S. and Yamamoto A. Two dimensional thin layer chromatographic separation of polar lipids and determination of phospholipids by phosphorus analysis of spots. Lipids. 1970:5: 494-496.

Saller R., Meier R. and Brignoli R. The use of silymarin in the treatment of liver diseases. Drugs. 2001:61: 2035–2063.

Sillanaukee P. Laboratory markers of alcohol abuse. Alcohol. 1996:31: 613–616.

Singh R.P. and Agawal R. Flavonoid antioxidant silymarin and skin cancer. Antioxid. Redox. Sign. 2002:4: 655–663.

Tapio S. and Grosche B. Arsenic in the aetiology of cancer. Mutat. Res. 2006:612:215-246.

Vijaya Padma V., Lalitha G., Shirony N.P. and Baskaran R. Effect of quercetin against lindane induced alterations in the serum and hepatic tissue lipids in wistar rats. Asian Pacific Journal of Tropical Biomedicine. 2012:910-915.

Wang C.H., Jeng J.S., Yip P.K., Chen C.L., Hsu L.I., Hsueh Y.M., Chiou H.Y., Wu M.M. and Chen C.J. Biological gradient between long-term arsenic exposure and carotid atherosclerosis. Circulation. 2002:105: 1804-1809

Watson A.D. Thematic review series: Systems biology approaches to metabolic and cardiovascular disorders. Lipidomics: a global approach to lipid analysis in biological systems. J. Lipid Res. 2006: 47: 2101-2111.

Wilson P., Abbott R. and Castelli W. High density lipoprotein cholesterol and mortality. The framingham heart study. Arteriosclerosis. 1988:8: 737-741.

Winterbourn C.C. Reconciling the chemistry and biology of reactive oxygen species. Nat. Chem. Biol. 2008: 4: 278–286.

Yih L., Peck K. and Lee T. Changes in gene expression profiles of human fibroblasts in response to sodium arsenite treatment. Carcinogenesis. 2002:23: 867–876.

Zhou Y.S., Du H., Cheng M.L., Liu J., Zhang X.J. and Xu L. The investigation of death from diseases caused by coal-burning type of arsenic poisoning. Chin. J. Endemiol. 2002:21: 484-486.

#### How to cite this article:

Muthumani M, Milton Prabu S., Silibinin attenuates arsenic induced alterations in serum and hepatic lipid profiles in rats. J App Pharm Sci. 2013; 3 (02): 132-138.